# Pemphigus vegetans with isolated involvement of the nose and chest: rare variant of pemphigus vulgaris\*

Raisa Ilena Caranhas Feitoza<sup>1</sup>, Mônica Santos<sup>1,2</sup>, Maria da Conceição Almeida Schettini<sup>3</sup>, Silvana de Albuquerque Damasceno Ferreira<sup>4</sup>

# DOI: http://dx.doi.org/10.1590/abd1806-4841.20198285

Abstract: Pemphigus vulgaris is chronic bullous disease that manifests as bullae and erosions of skin and mucosas, with intraepidermal suprabasal cleft formation seen in the histological examination. It has a rare variant called pemphigus vegetans, where vesicles and bullae are replaced by pustular, verrucous and hyperpigmented lesions, mainly in skin folds. The treatment is similar to that for classic pemphigus vulgaris. The authors present an exuberant case of pemphigus vegetans, covering the nose and chest exclusively, without oral or flexural lesions.

Keywords: Basement membrane; Pemphigus; Skin diseases, vesiculobullous; Treatment outcome

# INTRODUCTION

Pemphigus vulgaris is a chronic bullous dermatosis, characterized by bullae and erosions of skin and mucosas, caused by IgG autoantibodies against desmosomal glycoproteins Desmoglein 1 (Dsg 1) and 3 (Dsg 3), present on the surface of basal keratinocytes, resulting in loss of cell adhesion and the formation of intraepidermal cleft.1-3

In PV, vesiculobullous lesions rupture easily, leaving erosions and ulcers, mainly in oral mucosa.4 Pemphigus vegetans (PVeg) is a rare variant of PV, corresponding to 1-2% of cases, that is localized predominantly on flexural surfaces such as the axillae and groin, where pustules or vegetative plaques of verrucous and hyperpigmented aspect are visible.5,6

## CASE REPORT

An 89-year-old male was referred from the basic health unit with suspected skin cancer. He had crusted vegetative lesions in the anterior nasal cavity and on the nasal tip, without oral lesions (Figure 1). There was an erythematous plaque with ulcerations, thick crusts, and a flaccid bulla with purulent content in its lower portion, with three months of evolution and no improvement after antibiotic therapy (Figure 2).

After biopsy of the two affected areas, the histopathological examination of the lesions showed epidermis with hyperkeratosis, foci of parakeratosis, suprabasal intraepidermal cleft, and acantholytic cells along the basal layer and the hair follicles; and in the dermis, mononuclear inflammatory infiltrate in between the

Accepted 07 June 2018.

MAILING ADDRESS: Raisa Ilena Caranhas Feitoza E-mail: raisailena@hotmail.com

©2019 by Anais Brasileiros de Dermatologia

Received 12 March 2018.

tudy conducted at Fundação Alfredo da Matta, Manaus (AM), Brazil. Financial support: None. Conflict of interest: None

Department of Teaching and Research, Fundação Alfredo da Matta, Manaus (AM), Brazil.

Department of Dermatology, Universidade do Estado do Amazonas, Manaus (AM), Brazil. Department of Dermatology, Fundação Alfredo da Matta, Manaus (AM), Brazil.

Department of Histopathology, Fundação Alfredo da Matta, Manaus (ÁM), Brazil

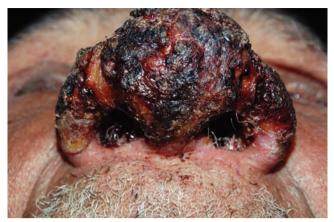

Figure 1: Thick crusts in anterior nasal cavity and on nasal tip with necrotic aspect

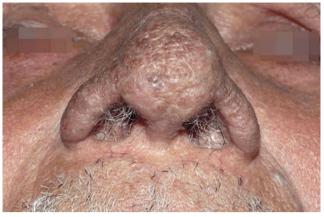

FIGURE 4: Clinical aspect of nose after treatment with prednisone

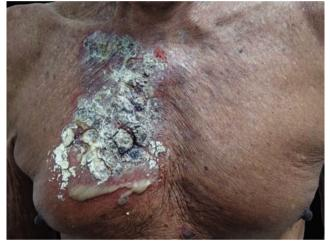

FIGURE 2: In chest, erythematous plaque, ulcerations, thick crusts, and flaccid bulla with purulent content in its lower portion

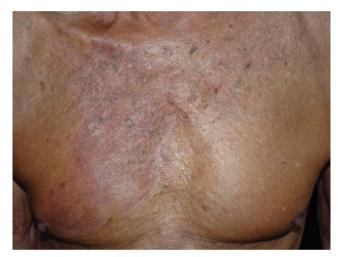

FIGURE 5: Chest without lesions or scars after treatment

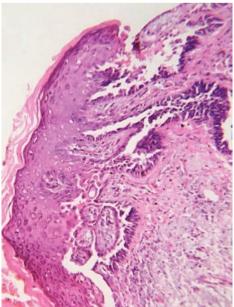

FIGURE 3: Histopathology examination showing hyperkeratosis, epidermal acanthosis, suprabasal cleft with acantholytic cells along the basal layer. (Hematoxylin & eosin, x400) basophilic degeneration of collagen (Figure 3). These findings were compatible with pemphigus vulgaris. In view of the clinical aspect and histopathological findings, the diagnosis of pemphigus vegetans was confirmed.

The patient was treated with prednisone at a dose of 1 mg/kg/day, with excellent response to treatment, evolving to complete remission of the condition (Figures 4 and 5).

## DISCUSSION

Originally described by Neumann in 1876, PVeg is a rare variant of PV, with two known subtypes: Neumann and Hallopeau.<sup>27</sup> The lesions of this type of pemphigus are primarily flexural but can affect other sites. Isolated involvement of the lips, face and foot has been described.<sup>25,6</sup> The clinical course is variable and may resemble PV, with periods of improvement and exacerbation, often requiring immunosuppressive drugs, or evolving to remission and control with low doses of corticosteroids.<sup>5,6</sup>

In addition to autoantibodies against Dsg 1 and Dsg 3, as in PV, there are reports of the presence of antibodies against desmocollin 1, desmocollin 2 and periplakin in PVeg cases.<sup>7</sup> Captopril and Enalapril, angiotensin-converting enzyme inhibitors, have been associated as inducers of this rare form of pemphigus.<sup>5,7</sup>

The histopathological findings that can be seen in PVeg are suprabasal acantholysis (equal to classic PV), epidermal hyperplasia, papillomatosis and eosinophilic infiltrate (intraepidermal eosinophilic microabscesses).<sup>56,7</sup>

In the reported case, PVeg presented with predominance of crusts and verrucous surface affecting only the nose and chest, without lesions of the oral mucosa or flexural areas. The clinical diagnosis was confirmed by the presence of suprabasal intraepidermal cleft with acantholytic keratinocytes in histopathological examination. Despite the exuberance of the lesions, the disease presented a benign course, evolving to total regression after systemic corticosteroid therapy.

### REFERENCES

- 1. Zhao CY, Murrell DF. Pemphigus vulgaris: an evidence-based treatment update. Drugs. 2015;75:271-84.
- Dhamija A, D'souza P, Meherda A, Kothiwala RK. Pemphigus vegetans: An unusual presentation. Indian Dermatol Online J. 2012;3:193-5.
- Cholera M, Chainani-Wu N. Management of Pemphigus Vulgaris. Adv Ther. 2016:33:910-58.
- Hammers CM, Stanley JR. Mechanisms of Disease: Pemphigus and Bullous Pemphigoid. Annu Rev Pathol, 2016;11:175-97.
- Adriano AR, Gomes Neto A, Hamester GR, Nunes DH, Di Giunta G. Pemphigus vegetans induced by use of enalapril. An Bras Dermatol.

2011;86:1197-200.

- Mergler R, Kerstan A, Schmidt E, Goebeler M, Benoit S. Atypical Clinical and Serological Manifestation of Pemphigus Vegetans: A Case Report and Review of the Literature. Case Rep Dermatol. 2017;9:121-30.
- Son YM, Kang HK, Yun JH, Roh JY, Lee JR. The neumann type of pemphigus vegetans treated with combination of dapsone and steroid. Ann Dermatol. 2011;23(Suppl 3):S310-3.

### AUTHORS' CONTRIBUTIONS

 Raisa Ilena Caranhas Feitoza
 Image: Original Content of the manuscript, Elaboration and writing of the manuscript, Obtaining, analyzing and interpreting the data, Intellectual participation in propaedeutic and/or therapeutic conduct of the cases studied, Critical review of the literature

 Manica Santas
 Image: Original Content of the cases studied, Critical review of the literature

Wonica Santos		0000-0003-0578-3270
Approval of the final version of the manuscript, Conception and planning of the study, Elaboration and writing of the manuscript, Obtaining, analyzing and interpreting the		
data, Effective participation in research orientation, Intellectual participation in propaedeutic and/or therapeutic conduct of the cases studied, Critical review of the manuscript		
Maria da Conceição Almeida Schettini		0000-0002-5763-5010
Maria da Conceição Almeida Schettini Intellectual participation in propaedeutic and/or thera		

Silvana de Albuquerque Damasceno Ferreira O000-0002-8873-0395 Intellectual participation in propaedeutic and/or therapeutic conduct of the cases studied

How to cite this article: Feitoza RIC, Santos M, Schettini MCA, Ferreira SAD. Pemphigus vegetans with isolated involvement of the nose and chest: rare variant of pemphigus vulgaris. An Bras Dermatol. 2019;94(4):476-8.