

Aysenur Botsali  *, Ercan Caliskan 

Department of Dermatology, Gulhane Training and Research Hospital, University of Health Sciences, Ankara, Turkey

* Corresponding author.

E-mail: abotsali@hotmail.com (A. Botsali).

Received 10 November 2020; accepted 31 December 2020
Available online 30 May 2022

<https://doi.org/10.1016/j.abd.2020.12.014>
0365-0596/ © 2022 Sociedade Brasileira de Dermatologia.
Published by Elsevier España, S.L.U. This is an open access article under the CC BY license (<http://creativecommons.org/licenses/by/4.0/>).

Necrobiosis lipoidica arising on an old burn scar in a patient with Hashimoto's thyroiditis[☆]



Dear Editor,

A 58-year-old female visited our department, complaining of asymptomatic skin lesions on the lower legs, which had appeared two years previously. She did not have diabetes; however, she had been diagnosed as having a goiter at almost the same time as when the skin lesions began and were under follow-up. Physical examination showed several well-circumscribed waxy brownish infiltrated plaques with elevated borders on the bilateral shins (Fig. 1A and 1B). Initial lesion arose on a burn scar, which had originally been caused by a Japanese electric foot warmer, that is

used in the bed in winter. Thereafter, similar lesions were increased in number in the surrounding areas and spread to another lower leg. Laboratory examination showed normal liver and renal function; however, anti-thyroglobulin antibody (209.2 IU/mL; normal <28) and anti-thyroid peroxidase antibody (269.1 IU/mL, normal <16) were elevated. Thyroid Stimulating Hormone (TSH), TSH receptor antibody, and free T3 and T4 thyroid hormones were all within normal limits. Histological examination revealed necrobiotic changes of collagen in the dermis, surrounded by granulomatous inflammatory reactions composed of lymphocytes, histiocytes, and multinucleated giant cells (Fig. 2A). Of note, lymphoid aggregates were observed at the periphery of the degenerated collagen in the lower dermis. Immunohistological examination showed intense expression of CD3+ T-cells (Fig. 2B) and CD20+ B-cells (Fig. 2C). High endothelial venules-associated pNad (MECA-79) epitopes were observed



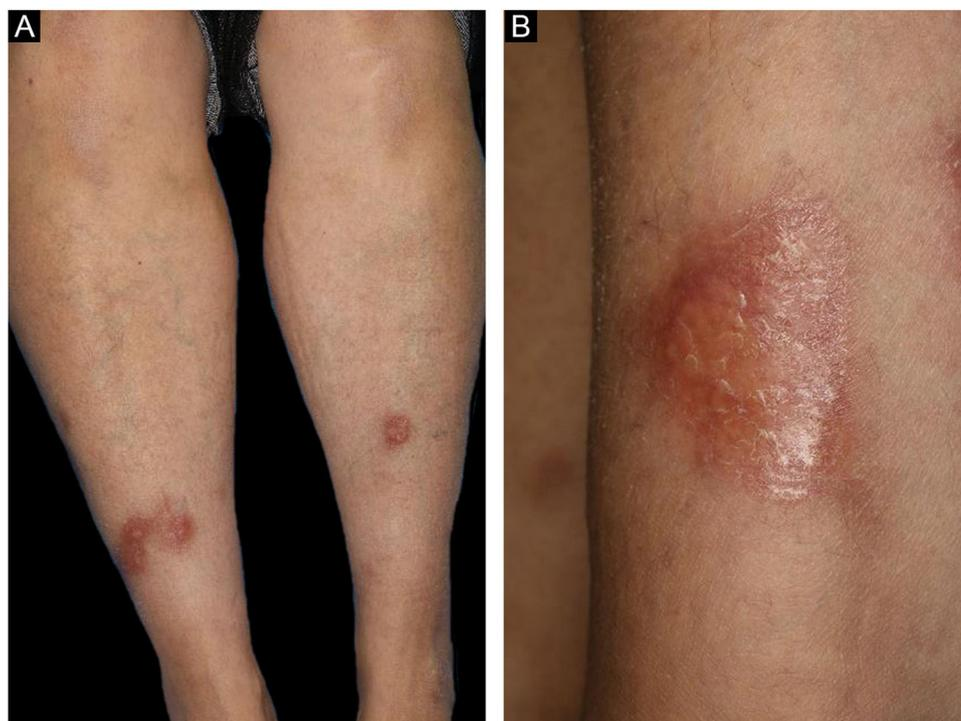

Figure 1 (A), Multiple, waxy brownish plaques on the bilateral shins with slightly elevated erythema at the periphery. (B), Close-up view.

[☆] Study conducted at the Department of Dermatology, Fukushima Medical University, Fukushima, Japan.

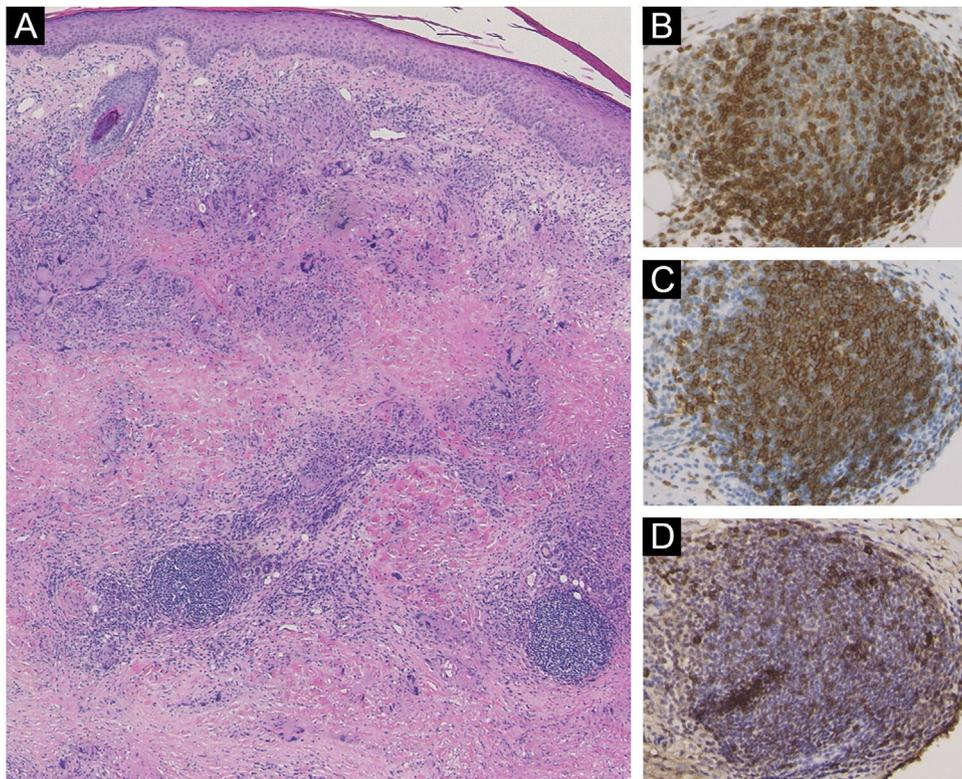

Figure 2 (A), Histological features showing horizontally arranged palisading histiocytes and multi-nucleated giant cells surrounding degenerated collagen in the dermis. Immunohistological examination showed that the lymphoid aggregates were positively stained for CD3 (B), CD20 (C), and pNAd (D).

within the lymphoid aggregates (Fig. 2D), and CXCL13 positive cells were scattered within the lymphoid clusters.

The most common disease associated with Necrobiosis Lipoidica (NL) is diabetes mellitus, which was observed in 43% of the patients with NL, while thyroid disorders were detected in 15%.¹ In the present case, NL and thyroid disease developed almost simultaneously. However, hormonal effects on the development of NL were unexpected because thyroid hormone levels were normal. Our patient developed NL as an initial lesion on the site of an old burn scar, which she received 40 years previously, then increased in number on the nearby areas unassociated with a burned scar. Burned sites undergo a reduction of immunity and thus become immunocompromised districts, where the immune behavior is compromised forever.² Alternatively, NL occurred on the old scar fortuitously.

Another unique point in the present case is the histological feature of lymphoid follicles in the biopsied specimen. Lymphoid follicle-like structures were reported in the lesional skin of NL at a frequency of 11% (34 of 310 cases).³ Ectopic lymphoid neogenesis is associated with the development of high endothelial venules and is mediated by homing chemokines such as CXCL13. IL-17 and IL-23 are associated with the development of lymphoid follicles.⁴ IL-17 causes induction of the lymphoid chemokine, CXCL13. In the present case, CD20 was detected in the center of the lymphoid follicles, whereas CD3 was observed diffusely. pNAd-positive cells were scattered within the lymphoid follicles. Recent studies have shown that IL-17 was abundantly detected in NL, which may induce granuloma formation by

suppressing regulatory T-cells.⁵ Further studies are needed to clarify the significance of ectopic lymphoid follicles in the pathogenesis of NL.

Financial support

None declared.

Authors' contributions

Shohei Igari: Designed the study; performed the study and contributed to analysis and interpretation of data; wrote the drafting the manuscript; approved the final version of the manuscript.

Mayu Sato: Performed the study and contributed to analysis and interpretation of data; approved the final version of the manuscript.

Toshiyuki Yamamoto: Designed the study; revised the manuscript for important intellectual content; approved the final version of the manuscript.

Conflicts of interest

None declared.

References

1. Erfurt-Berge C, Dissemond J, Schwede K, Anna-Theresa S, Ghazal PA, Wollina U, et al. Updated results of 100 patients on clinical features and therapeutic options in necrobiosis lipoidica in a retrospective multicentre study. *Eur J Dermatol.* 2015;25:595–601.
2. Piccolo V, Baroni A, Russo T, Schwartz RA. 'Ruocco's immunocompromised cutaneous district. *Int J Dermatol.* 2016;55:135–41.
3. Alegre VA, Winkelmann RK. A new histopathologic feature of necrobiosis lipoidica diabetorum: lymphoid nodules. *J Cutan Pathol.* 1988;15:75–7.
4. Jones GW, Jones SA. Ectopic lymphoid follicles: inducible centres for generating antigen-specific immune responses within tissues. *Immunology.* 2016;147:141–51.
5. Nakamura-Wakatsuki T, Yamamoto T. Palmoplantar pustulosis associated with necrobiosis lipoidica: a possible role of tumor necrosis factor- α and interleukin-17. *J Dermatol.* 2014;41:461–2.

Shohei Igari  , Mayu Sato  , Toshiyuki Yamamoto  *Department of Dermatology, Fukushima Medical University, Fukushima, Japan*

* Corresponding author.

E-mail: shohey19@fmu.ac.jp (S. Igari).

Received 16 July 2020; accepted 15 October 2020

Available online 14 June 2022

<https://doi.org/10.1016/j.abd.2020.10.022>0365-0596/ © 2022 Published by Elsevier España, S.L.U. on behalf of Sociedade Brasileira de Dermatologia. This is an open access article under the CC BY license (<http://creativecommons.org/licenses/by/4.0/>).

Plantar Spitz nevus mimicking melanoma[☆]



Dear Editor,

Spitz nevus is a benign melanocytic lesion with peculiar clinical, dermoscopic and histopathological features, which are often confused with those of melanoma, making its diagnosis a challenge. While melanocytic nevi are relatively common on the palmoplantar region, Spitz nevus rarely affects this site, with few reports in the literature.¹

This case report describes a 20-year-old female patient, phototype III, with a complaint of a spot on the plantar surface for years, with recent growth. On the left plantar region, she had a blackened macula measuring 0.5 cm, with precise limits and irregular edges (Fig. 1). Dermoscopy showed a melanocytic lesion with a whitish blue veil in the center and peripheral brownish homogeneous areas, with a fibrillar pattern at one o'clock position (Fig. 2). An excisional biopsy was performed, with hypotheses of blue nevus and acrolentiginous melanoma. The anatomopathological examination revealed a compound fusocellular-epithelioid melanocytic nevus compatible with a Spitz nevus (Fig. 3).

According to a publication by Wiedemeyer et al. in 2018, acral Spitz nevus has a predilection for the plantar region of young female adults, a finding consistent with the present case. Moreover, it was observed that the acral variant is predominantly pigmented, with irregular borders and a larger size than conventional acral nevi. Such characteristics raise suspicion for malignancy, including atypical nevus and melanoma in the differential diagnosis.¹

Dermoscopy is a valuable tool in the clinical diagnosis of pigmented lesions. Basically, in the case of acral melanocytic lesions, the parallel ridge pattern or diffuse, irregular pigmentation is highly suggestive of melanoma; the parallel furrow pattern prevails in benign melanocytic nevi.^{2,3} Regarding acral Spitz nevus, however, it is possible to find varied patterns with more than one component,

and the lack of specific findings makes it difficult to exclude malignancy.⁴

In parallel, the confocal reflectance microscopy (CRM) is a non-invasive imaging test that has helped to differentiate between benign nevi and melanomas. However, its use is limited in the investigation of acral lesions due to the palmoplantar stratum corneum thickness, which makes observation of deeper structures difficult.⁵ Histopathologically, the classic Spitz nevus presents large, spindle-shaped, and/or epithelioid melanocytes, with abundant eosinophilic cytoplasm, vesicular nucleus and small nucleolus. In acral



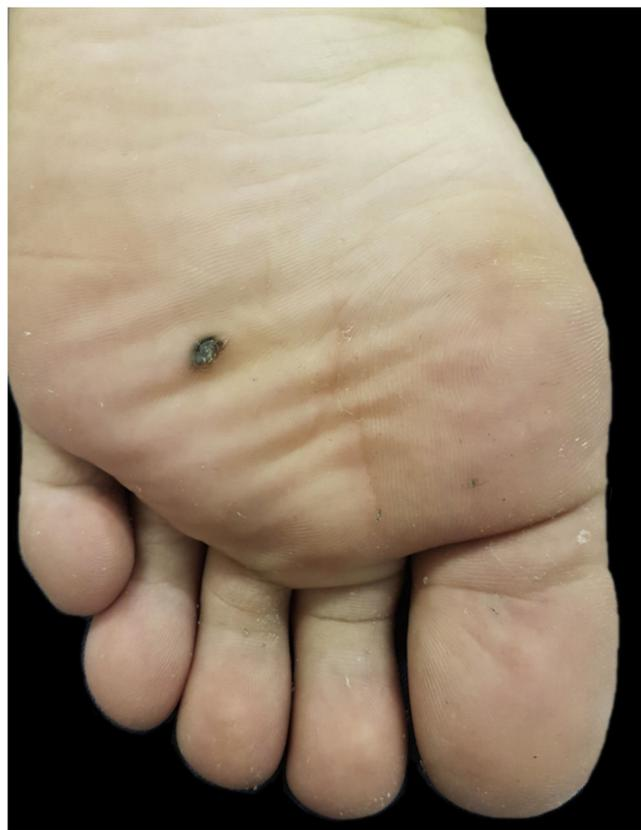

Figure 1 Blackened macule measuring 0.5 cm on the left plantar region.

[☆] Study conducted at the Dermatology Clinic, Santa Casa de Misericórdia de São Paulo, São Paulo, SP, Brazil.