




Conflicts of interest

None declared.

References

1. Caccavale S, Calabrese G, Mattiello E, Broganelli P, Ramondetta A, Pieretti G, et al. Cutaneous melanoma arising in congenital melanocytic nevus: a retrospective observational study. *Dermatology*. 2020;14:1–6.
2. Kopf AW, Bart RS, Hennessey P. Congenital nevocytic nevi and malignant melanomas. *J Am Acad Dermatol*. 1979;1:123–30.
3. Wu PA, Mancini AJ, Marghoob AA, Frieden IJ. Simultaneous occurrence of infantile hemangioma and congenital melanocytic nevus: coincidence or real association? *J Am Acad Dermatol*. 2008;58 Suppl:S16–22.
4. Tannous ZS, Mihm Jr MC, Sober AJ, Duncan LM. Congenital melanocytic nevi: clinical and histopathologic features, risk of melanoma, and clinical management. *J Am Acad Dermatol*. 2005;52:197–203.
5. Zaal LH, Mooi WJ, Klip H, Horst CMAM. Risk of malignant transformation of congenital melanocytic nevi: a retrospective nationwide study from The Netherlands. *Plast Reconstr Surg*. 2005;116:1902–9.
6. Sahin S, Levin L, Kopf AW, Rao BK, Triola M, Koenig K, et al. Risk of melanoma in mediumsized congenital melanocytic nevi: a follow-up study. *J Am Acad Dermatol*. 1998;39:428–33.
7. Seidenari S, Martella A, Pellacani G. Polarized light-surface microscopy for description and classification of small and mediumsized congenital melanocytic naevi. *Acta Derm Venereol*. 2003;83:1–6.
8. Fernandes NC, Machado JLR. Estudo clínico dos nevos melanocíticos congênitos na criança e no adolescente. *An Bras Dermatol*. 2009;84:129–35.

9. Cengiz FP, Emiroglu N, Ozkaya DB, Su O, Onsun N. Dermoscopic features of small, medium, and large-sized congenital melanocytic nevi. *Ann Dermatol*. 2017;29:26–32.
10. Changchien L, Dusza SW, Agero ALC, Korzenko AJ, Braun RP, Sachs D, et al. Age- and site-specific variation in the dermoscopic patterns of congenital melanocytic nevi: an aid to accurate classification and assessment of melanocytic nevi. *Arch Dermatol*. 2007;143:1007–14.
11. Stefanaki C, Soura E, Stergiopoulou A, Kontochristopoulos G, Katsarou A, Potouridou I, et al. Clinical and dermoscopic characteristics of congenital melanocytic naevi. *J Eur Acad Dermatol Venereol*. 2018;32:1674–80.

Camila Roos Mariano da Rocha  a,*,
Thais Corsetti Graziotin  b,
Renan Rangel Bonamigo  a,c,d

^a Universidade Federal de Ciências da Saúde de Porto Alegre, Porto Alegre, RS, Brazil

^b Escola de Medicina, Pontifícia Universidade Católica do Rio Grande do Sul, Porto Alegre, RS, Brazil

^c Faculdade de Medicina, Universidade Federal do Rio Grande do Sul, Porto Alegre, RS, Brazil

^d Dermatology Service, Irmandade Santa Casa de Misericórdia de Porto Alegre, Porto Alegre, RS, Brazil

* Corresponding author.

E-mail: camilamarianodarocha@gmail.com (C.R. Rocha).

Received 25 November 2020; accepted 20 March 2021

Available online 22 July 2022

<https://doi.org/10.1016/j.abd.2021.03.016>
0365-0596/ © 2022 Published by Elsevier España, S.L.U. on behalf of Sociedade Brasileira de Dermatologia. This is an open access article under the CC BY license (<http://creativecommons.org/licenses/by/4.0/>).

Dermoscopy and ultrasonography of Kaposi's sarcoma nodules: new insights to guide intralesional chemotherapy?[☆]



Dear Editor,

Kaposi's Sarcoma (KS) is a rare, Human Herpes Virus 8 (HHV-8) associated angioproliferative low-grade mesenchymal neoplasm, characterized by cutaneous patches, plaques, and nodules.¹

Dermoscopy and Ultrasonography (US) are useful complementary techniques in the study of KS lesions,^{2,3} the latter also providing valuable guidance for intralesional treatment.⁴ Correlation between dermoscopic, and ultrasonographic findings has not been reported in KS. Herein, we describe two cases of treatment-naïve, medium-to-large-

sized KS nodules with complex architectural and vascular features, assessed by means of dermoscopy, and the US. We speculate that non-invasive recognition of complex KS lesional structure may aid in the adequate management of intralesional chemotherapy.

Patient 1

An eighty-two-year-old male with biopsy-proven, long-standing, classic KS and an otherwise unremarkable medical history complained of a newly formed lesion on the left heel, clinically appearing as a violaceous 9 × 6 mm nodule, with a peripheral scaly collarette. Dermoscopy showed two violaceous, large vascular areas separated by a white grayish structureless area (Fig. 1a–b). At the B-mode examination, the lesion presented an oval hypoechoic structure with well-demarcated edges and with an inner median normoechoic septum delimitating two separate subunits. Color Doppler examination revealed that the subunits were supplied by two different blood vessels. Moreover, their blood flow did

[☆] Study conducted at the Dermatology Unit of Fondazione IRCCS Ca' Granda Ospedale Maggiore Policlinico in Milan, Italy.

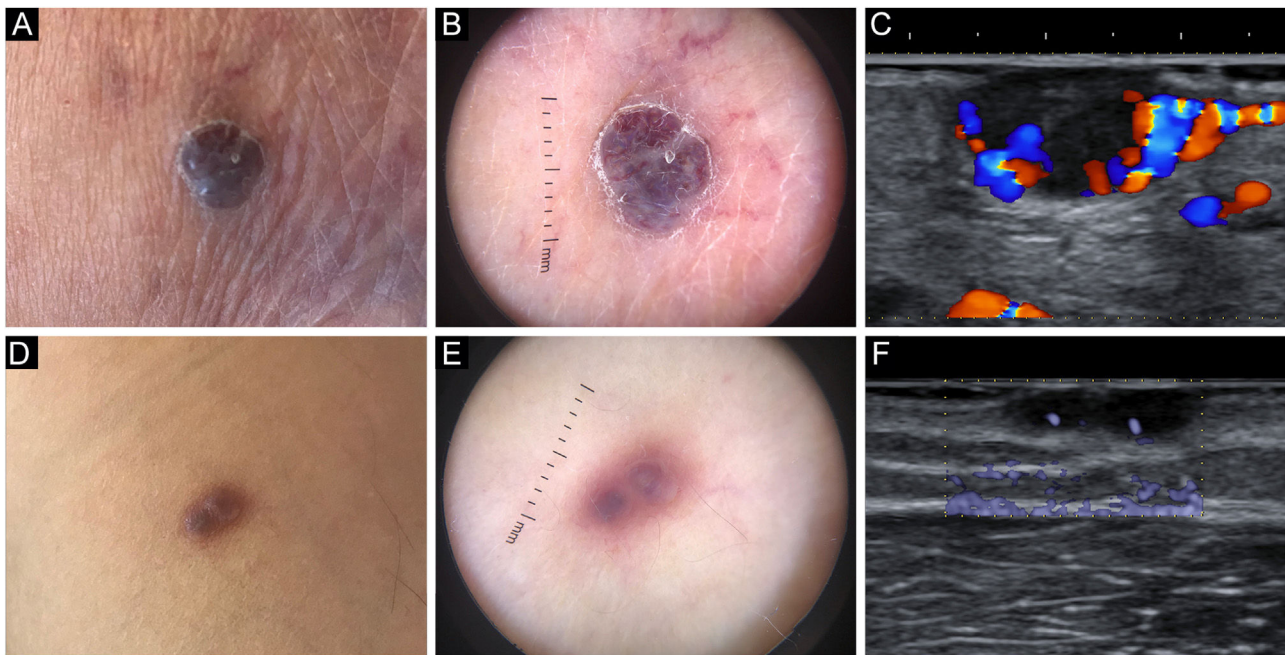

Figure 1 Clinical, dermoscopic (Dermlite DL200 Hybrid handheld device, 3 Gen, San Juan Capistrano, CA) and sonographic (ARIETTA 850 multifrequency 15.0–18.0 MHz linear array transducer, Hitachi Medical Systems®, Zug, Switzerland) appearance of studied lesions from patients 1 (A–C) and 2 (D–F).

not communicate to a significant degree (Fig. 1c/Video 1 – supplementary material).

Patient 2

A sixty-three-year-old male with biopsy-proven, long-standing, classic KS and an unremarkable history came in for consultation due to the appearance of an angiomatic 7 × 5 mm nodule on his right arm, presenting with a smooth surface and a faded border. Dermoscopy highlighted two violaceous structureless areas on a pinkish-brownish background, divided by a somewhat paler area laying in-between; moreover, no vascular structures could be appreciated (Fig. 1d–e). On B-mode ultrasonography, the nodule presented two contiguous subunits and a septum-like structure could be noted in the center of the lesion. eFlow mode images confirmed the presence of distinct vascular peduncles supplying each subunit (Fig. 1f).

Adequate for size intralesional treatment with vincristine was offered in both cases, meaning the quantity of vincristine infiltrated was proportional to the largest diameter of the nodule, as measured clinically and dermoscopically.⁵ More specifically, 0.09 mL and 0.07 mL of vincristine sulfate (Vincristina Teva, Teva Italia Srl®, Assago, Italy) at a concentration of 1 mg/mL were administered in Patients 1 and 2, respectively.

Complete response was achieved in both cases, with no clinical evidence of recurrence in 12 months of follow-up.

Intralesional drug administration is particularly advantageous in nodular KS lesions, leveraging the presence

of a pseudo-capsule for drug containment and concentration. Therapeutic failures and even paradoxical worsening in the days following the injection are rare but have been described. Known predisposing factors include large (7–8 mm) lesional size and plantar and lateral plantar localization of the nodule.⁵ Septations delimiting autonomous vascular spaces within nodular KS lesions may theoretically lead to drug entrapment, relative over-filling, and subsequent inflammatory activation in surrounding tissues upon treatment. We presented two KS cases in which dermoscopy revealed whitish grayish structureless areas corresponding to septa upon ultrasonography. Further research is required to demonstrate a causal relationship between structural complexity and a proportion of the therapeutic failures observed with intralesional chemotherapy.

Although no definite recommendations can be given at this time, we argue that it would be cautious to screen nodular KS lesions for dermoscopic features suggestive of septations prior to intralesional treatment. Should any be noticed, a sonographic study as well as US-guided vincristine administration could be offered.⁴

Financial support

None declared.

Authors' contributions

Gianluca Nazzaro: Approval of the final version of the manuscript; elaboration and writing of the manuscript; obtaining, analyzing, and interpreting the data; intellectual

participation in propaedeutic and/or therapeutic conduct of studied cases; critical review of the literature; critical review of the manuscript.

Athanasia Tourlaki: Approval of the final version of the manuscript; elaboration and writing of the manuscript; obtaining, analyzing, and interpreting the data; intellectual participation in propaedeutic and/or therapeutic conduct of studied cases; critical review of the literature; critical review of the manuscript.

Carlo Alberto Maronese: Approval of the final version of the manuscript; elaboration and writing of the manuscript; obtaining, analyzing, and interpreting the data; intellectual participation in propaedeutic and/or therapeutic conduct of studied cases; critical review of the literature; critical review of the manuscript.

Enrico Zelin: Approval of the final version of the manuscript; critical review of the manuscript.

Emanuela Passoni: Approval of the final version of the manuscript; intellectual participation in propaedeutic and/or therapeutic conduct of studied cases; critical review of the manuscript.

Lucia Brambilla: Approval of the final version of the manuscript; intellectual participation in propaedeutic and/or therapeutic conduct of studied cases; critical review of the manuscript.

Conflicts of interest

None declared.

Appendix A. Supplementary material.

Supplementary material related to this article can be found, in the online version, at doi:<https://doi.org/10.1016/j.abd.2021.03.017>.

References

1. Schwartz RA, Micali G, Nasca MR, Scuderi L. Kaposi sarcoma: a continuing conundrum. *J Am Acad Dermatol.* 2008;59:179–206.
2. Yılmaz TE, Akay BN, Heper AO. Dermoscopic findings of Kaposi sarcoma and dermatopathological correlations. *Australas J Dermatol.* 2020;61:e46–53.
3. Carrascosa R, Alfageme F, Roustán G, Suarez MD. Skin Ultrasound in Kaposi Sarcoma. *Actas Dermosifiliogr.* 2016;107:e19–22.
4. Nazzaro G, Genovese G, Tourlaki A, Passoni E, Berti E, Brambilla L. Ultrasonographic intraoperative monitoring and follow-up of Kaposi's sarcoma nodules under treatment with intralesional vincristine. *Skin Res Technol.* 2019;25:200–3.
5. Brambilla L, Bellinva M, Tourlaki A, Scoppio B, Gaiani F, Boneschi V. Intralesional vincristine as first-line therapy for nodular lesions in classic Kaposi sarcoma: a prospective study in 151 patients. *Br J Dermatol.* 2010;162:854–9.

Gianluca Nazzaro ^a, Athanasia Tourlaki ^a, Carlo Alberto Maronese ^{a,b,*}, Enrico Zelin ^c, Emanuela Passoni ^a, Lucia Brambilla ^a

^a *Dermatology Unit, Fondazione IRCCS Ca' Granda Ospedale Maggiore Policlinico, Milan, Italy*

^b *Department of Pathophysiology and Transplantation, Università degli Studi di Milano, Milan, Italy*

^c *Dermatology & Venereology Department, Dermatology Clinic, Maggiore Hospital, University of Trieste, Trieste, Italy*

* Corresponding author.

E-mail: carlo.maronese@unimi.it (C.A. Maronese).

Received 8 February 2021; accepted 9 March 2021
Available online 15 July 2022

<https://doi.org/10.1016/j.abd.2021.03.017>

0365-0596/ © 2022 Sociedade Brasileira de Dermatologia.

Published by Elsevier España, S.L.U. This is an open access article under the CC BY license (<http://creativecommons.org/licenses/by/4.0/>).

Dermoscopy in synchronous melanomas: a case series[☆]



Dear editor,

About 5% of the patients diagnosed with melanoma will have a second primary melanoma, and it is estimated that 26% to 40% of them are synchronous.¹ Synchronous tumors are defined as those diagnosed at the same time or within a three-month interval.²

Melanomas can exhibit a broad spectrum of dermoscopic presentations and the pattern in synchronous cases has been evaluated in only a few studies. It has been suggested that if endogenous and exogenous factors for an individual remain the same, the clinical and dermoscopic features of the

lesions should be similar.³ Most of the data come from two publications by Moscarella et al., who evaluated the dermoscopy of multiple melanomas and included 32 patients with synchronous neoplasms in one study and 18 cases in the other.^{2,3} The first study showed that synchronous lesions were more likely to exhibit similar dermoscopy when compared with metachronous melanomas.³ In the other study, dermoscopic similarity was correlated with advanced age and photodamage, not being related to synchronicity.² In addition to these studies, four reports of patients with synchronous melanomas were identified in studies that compared the dermoscopy of the lesions.^{4–7}

A retrospective study of patients with synchronous primary cutaneous melanomas attended between July 2016 and December 2019, is presented here, comparing the lesions regarding the histopathological, clinical, and dermoscopic aspects. This is the first study carried out in a South American population.

[☆] Study conducted at the Centro de Dermatologia Dona Libânia, Fortaleza, CE, Brazil.